

Fig. 1: Intraoperative Scan (A: before cancer resection, B: after complete ablation, C: the free DIEP flap) before breast reconstruction with the Sense Scanner.

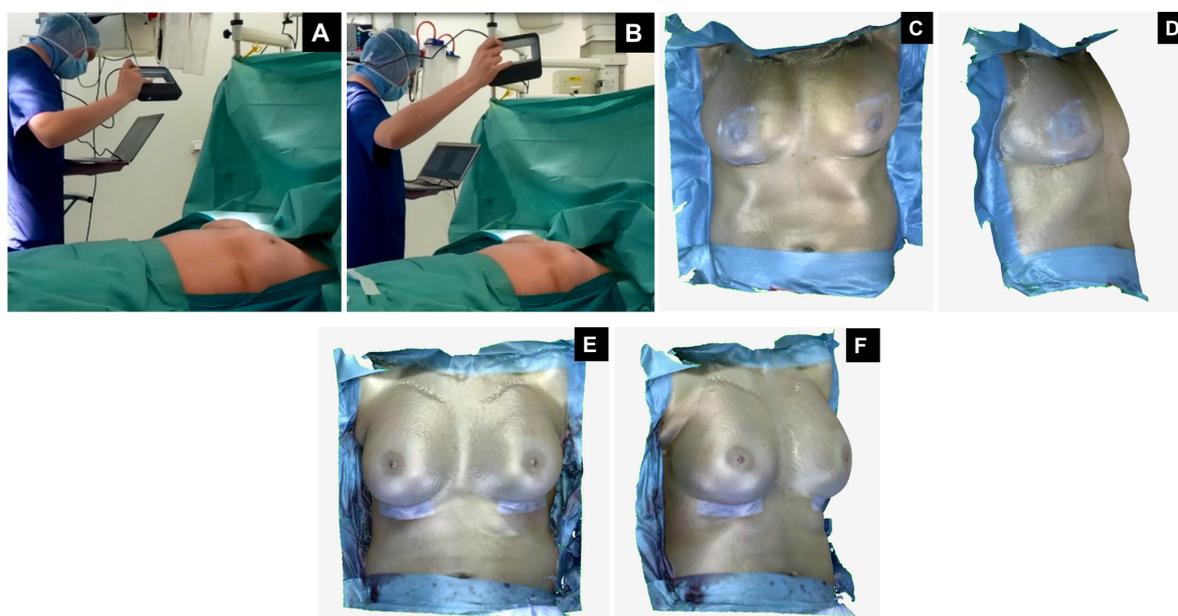

Fig. 2: Intraoperative 3-D Scan with the Sense in an aesthetic breast augmentation. A – B shows the scan method, C – D the preoperative, and E – F the postoperative results intraoperatively.

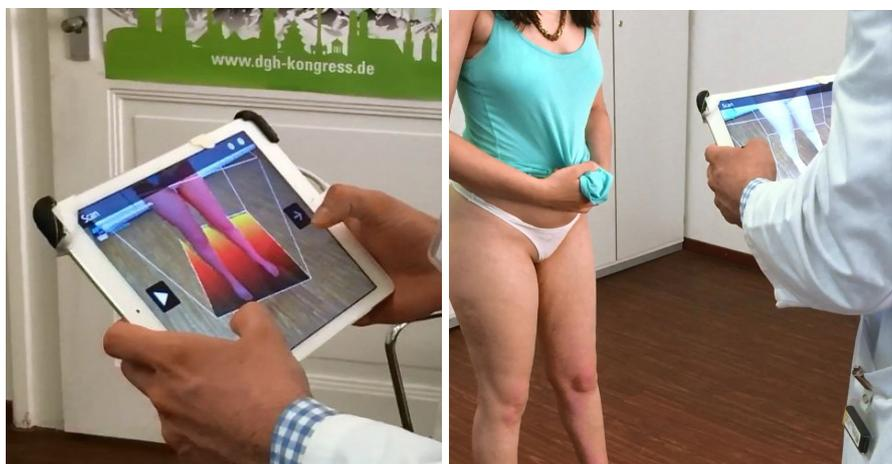

Fig.3: 3-D Scan with the iSense of a young female with lymphedema of her thighs.